ILUSTRACIONES SISTEMA MUSCULAR

MICROESTRUTURA DO MÚSCULO ESQUELÉTICO (páx: 14)

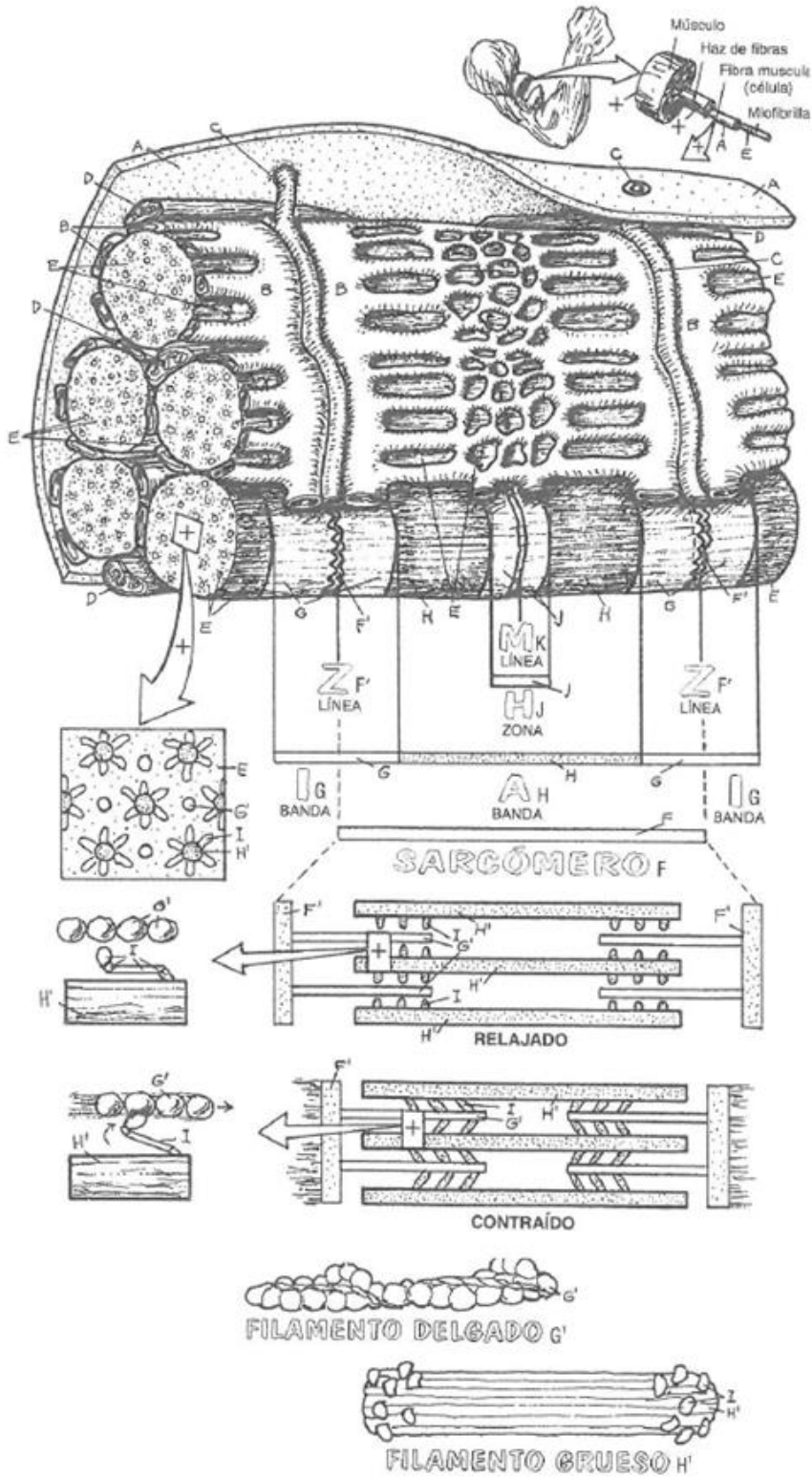

INTRODUCCIÓN AO MÚSCULO ESQUELÉTICO (páx:44)

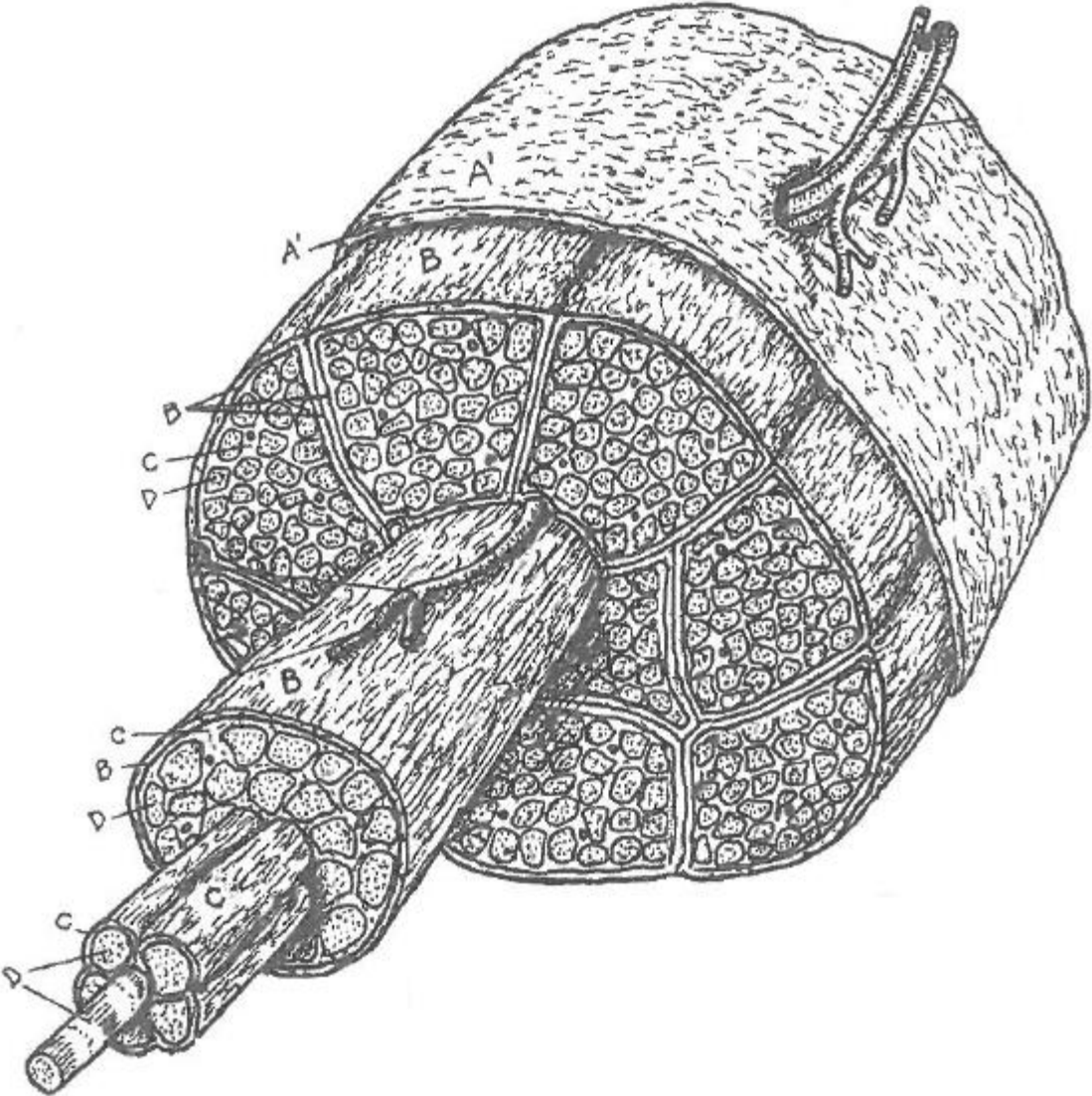

MÚSCULOS DA EXPRESIÓN FACIAL

(páx: 46)



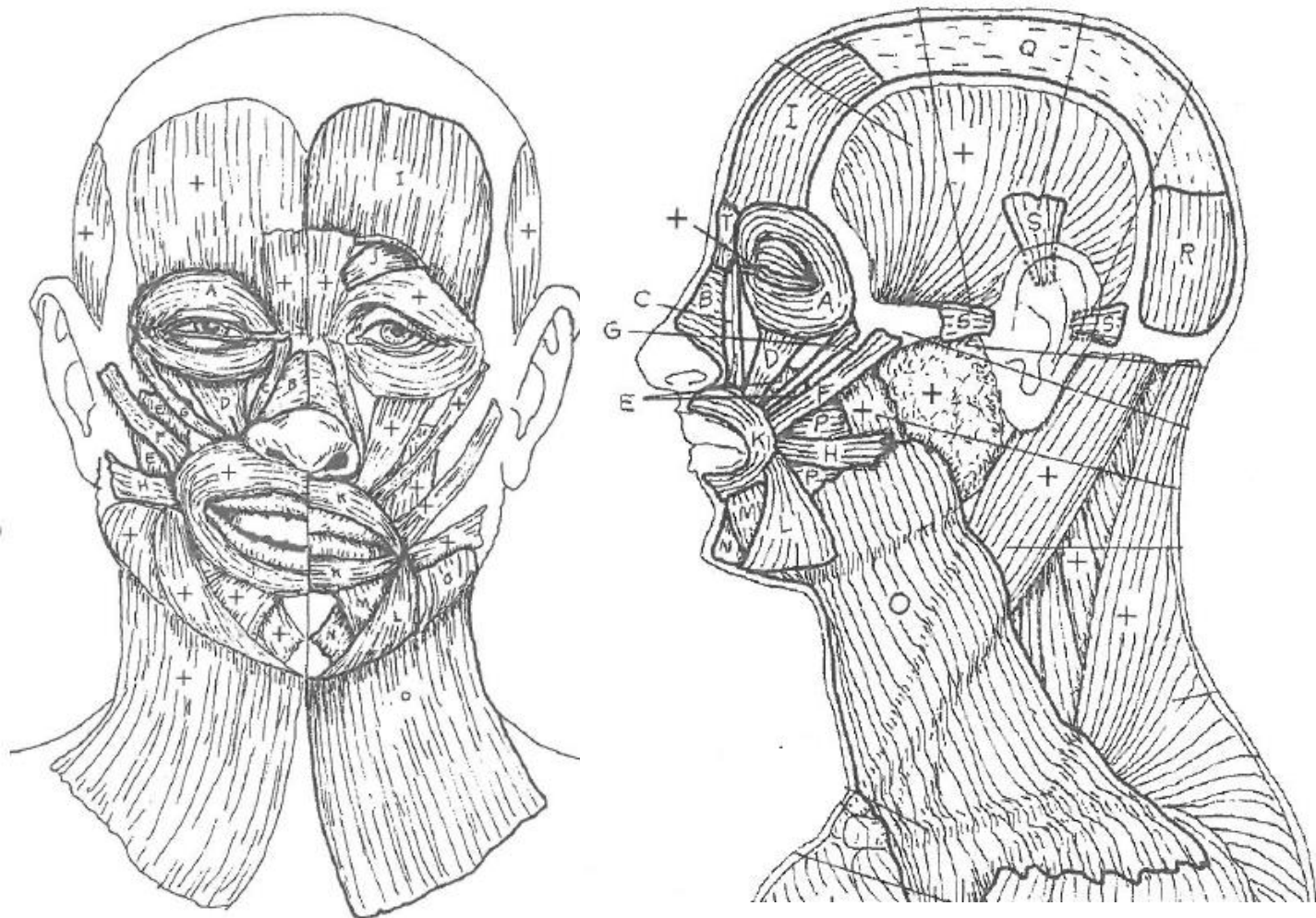

MÚSCULOS DA MASTIGACIÓN (páx: 47)



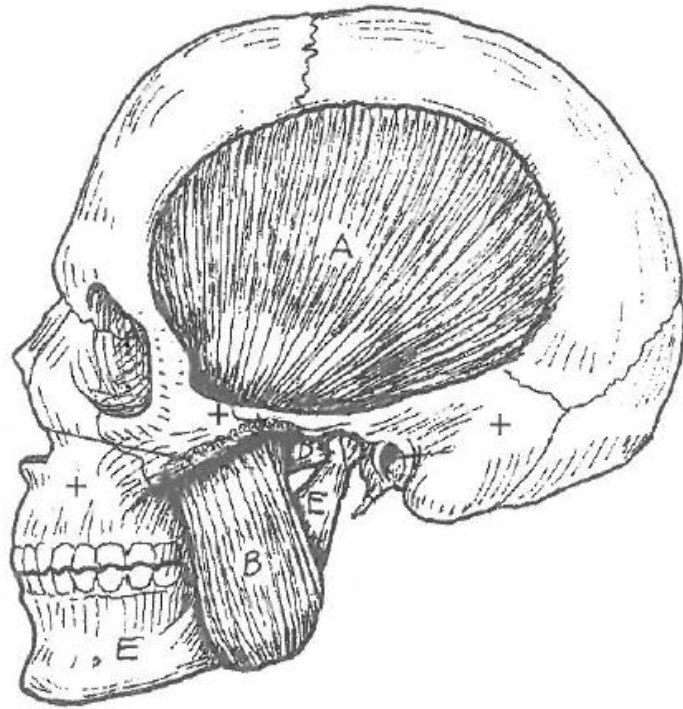

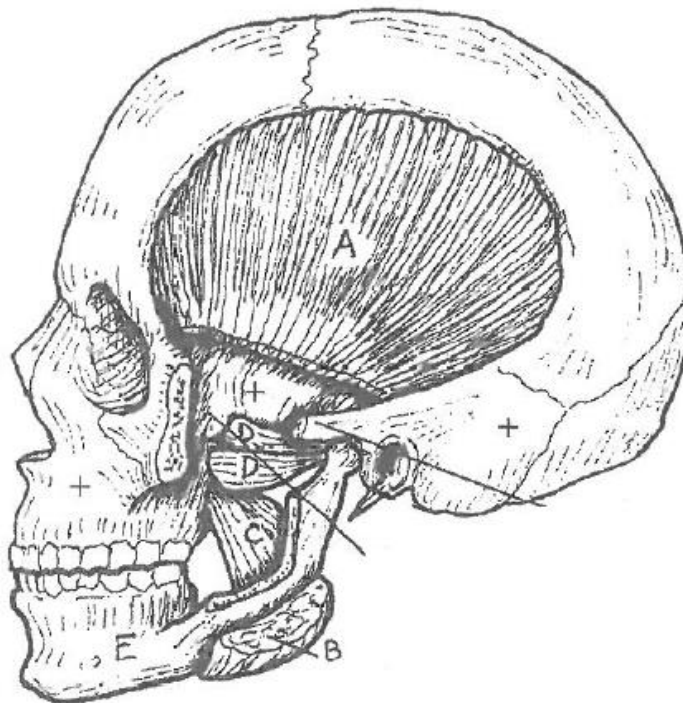

MÚSCULOS ANTERIORES E LATERALES DO PESCOZO (páx: 48)



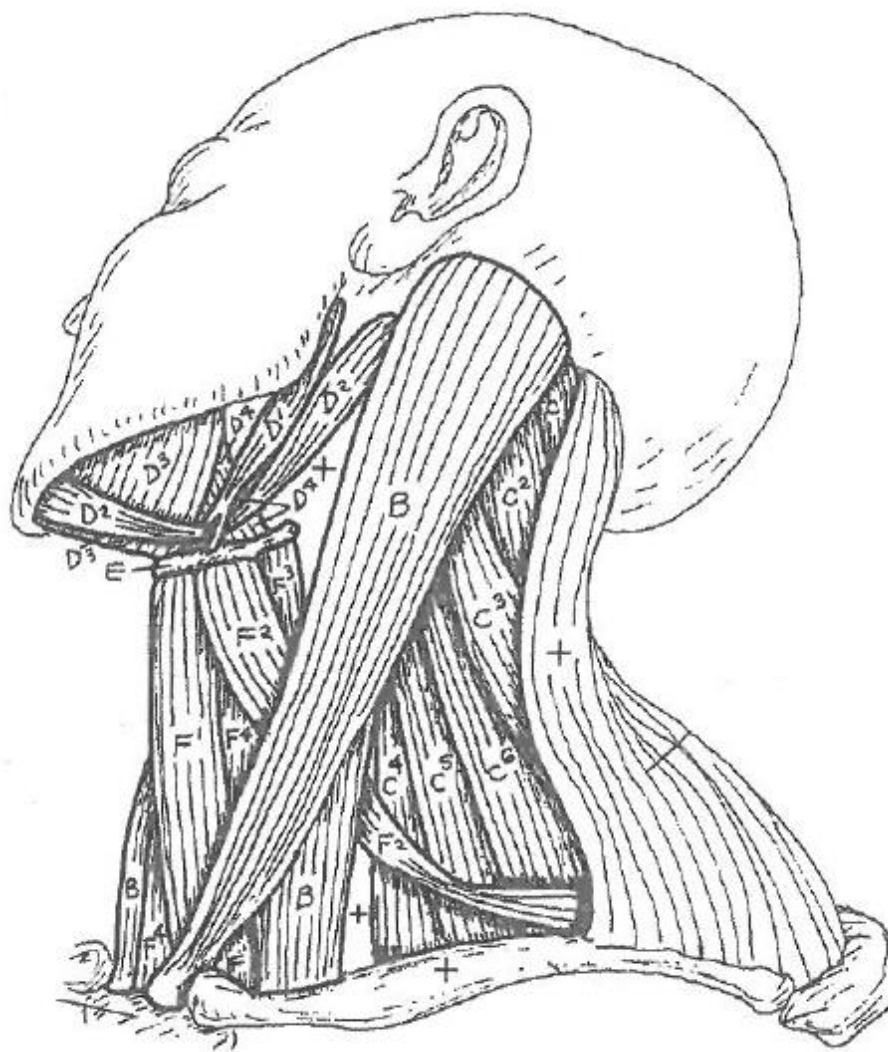

MÚSCULOS DA PAREDE ABDOMINAL ANTERIOR (páx: 51)



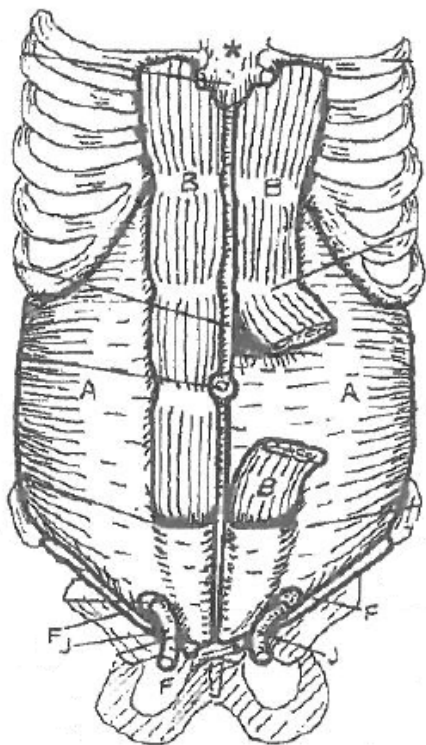

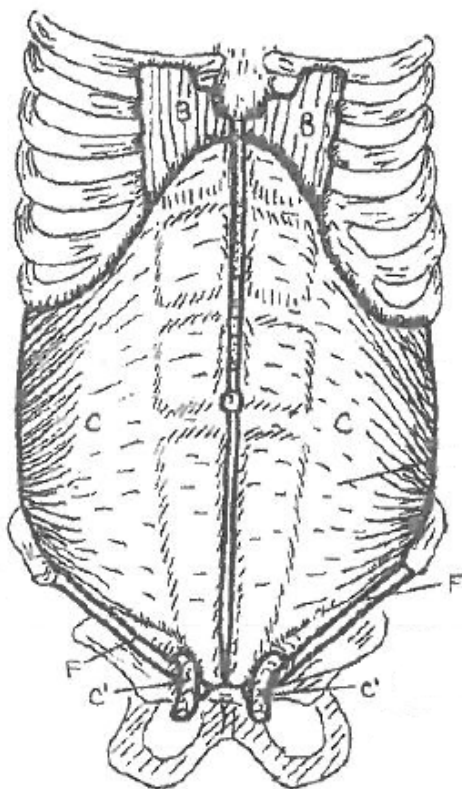

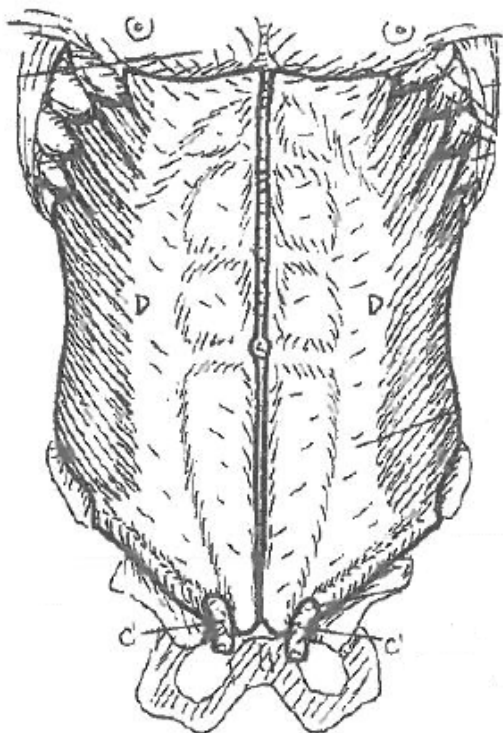

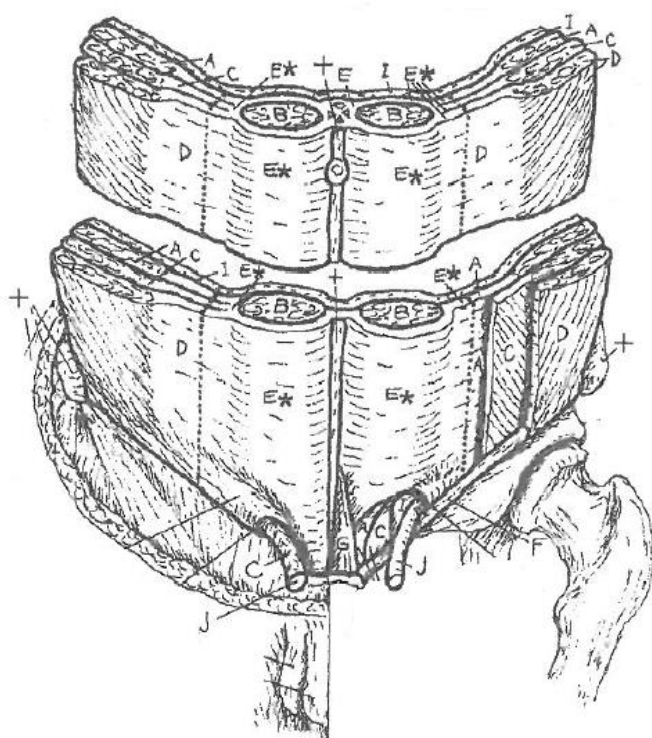

MÚSCULOS DA ESTABILIZACIÓN ESCAPULAR (páx: 54)



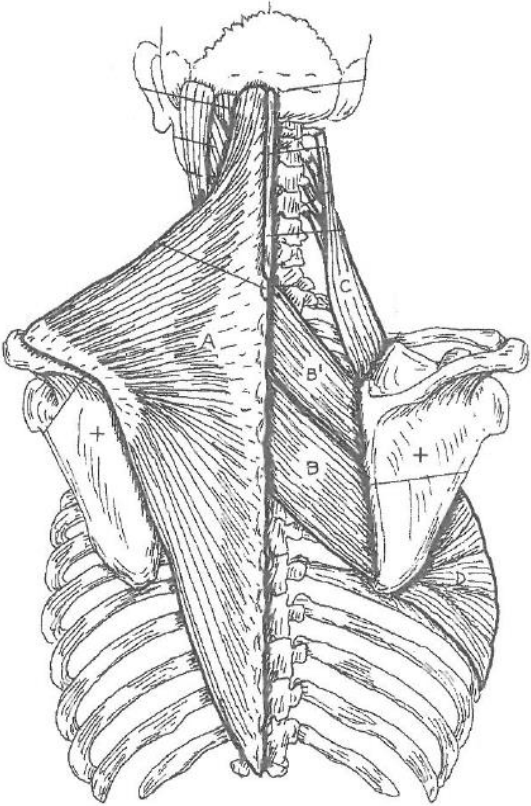

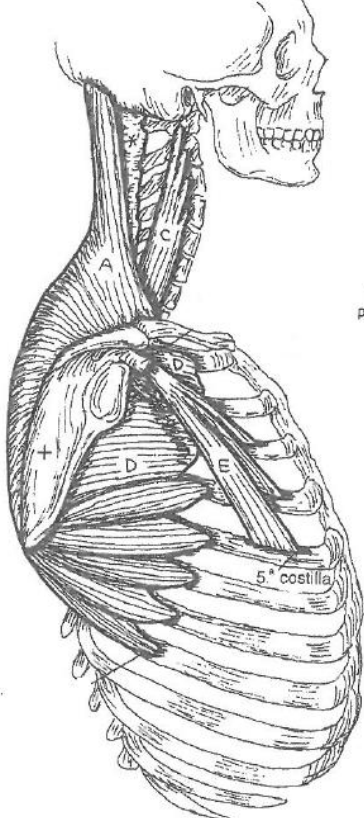

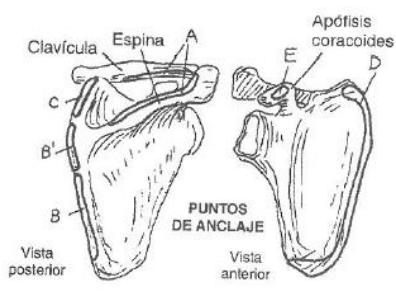

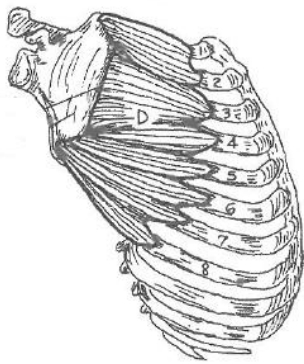

MÚSCULOS DO MANGUITO MUSCULOTENDINOSO (páx: 55)



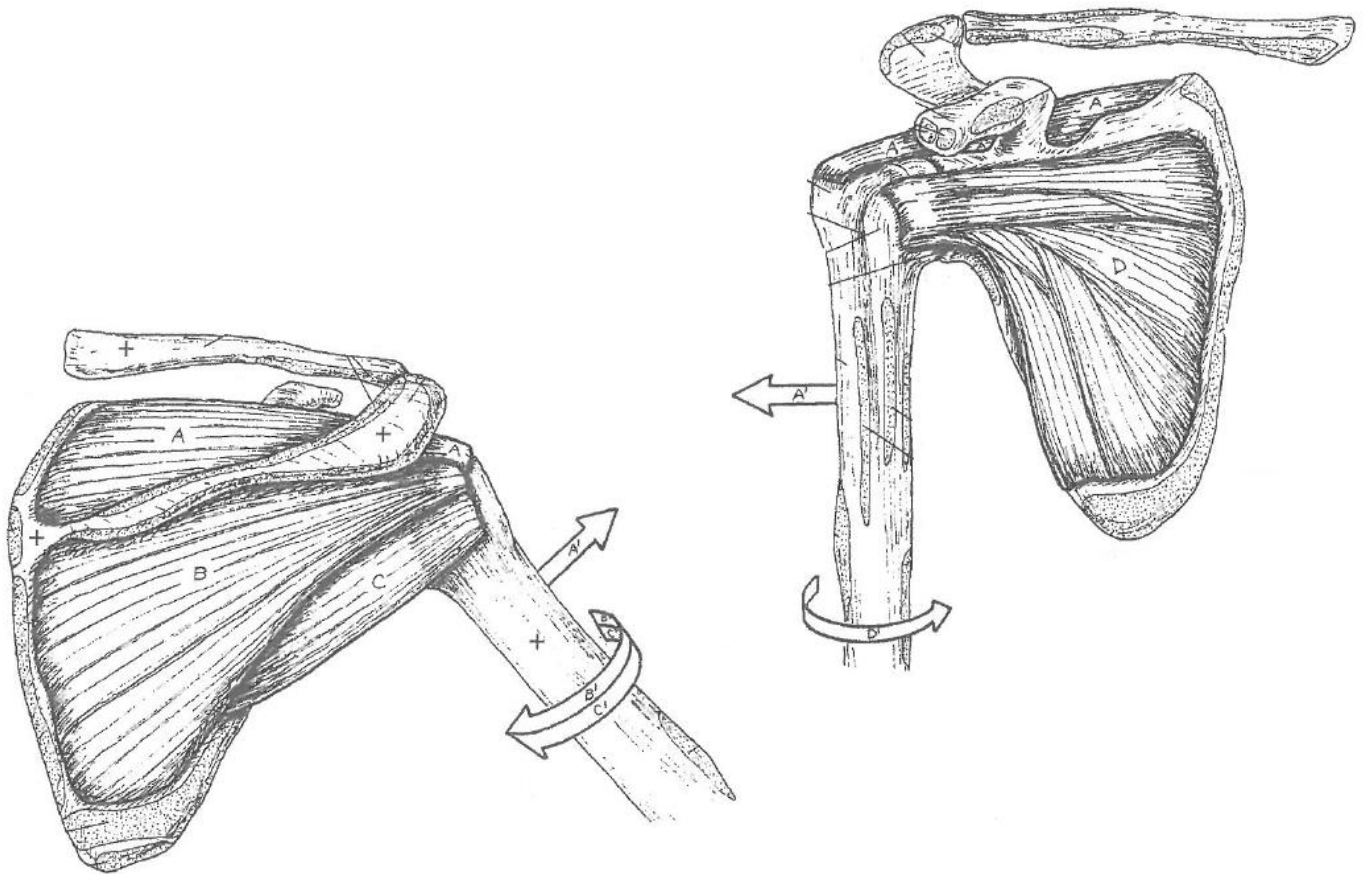

MOVILIZADORES DA ARTICULACIÓN DO OMBREIRO (páx: 56)



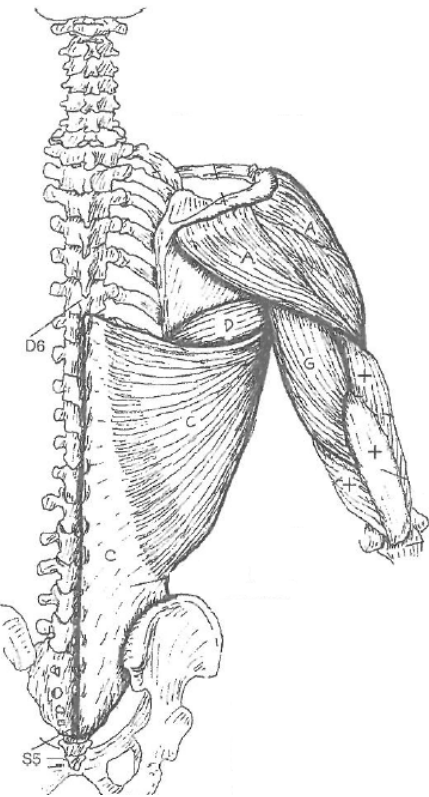

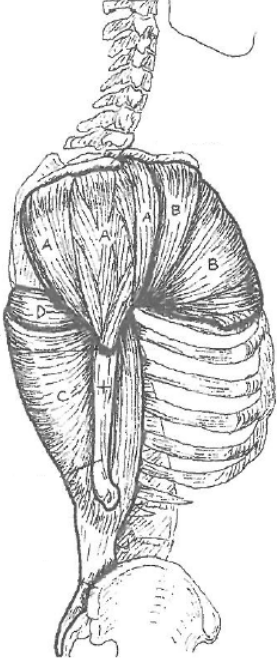

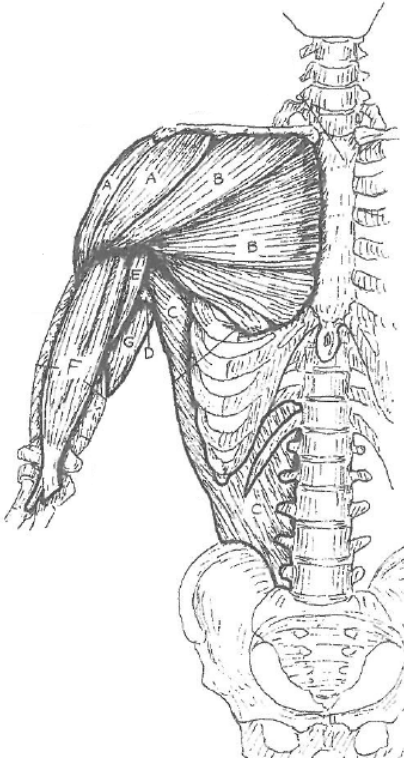

MOVILIZADORES DE LAS ARTICULACIONES DO CÓBADO E RADIOCUBITAIS (páx:57)



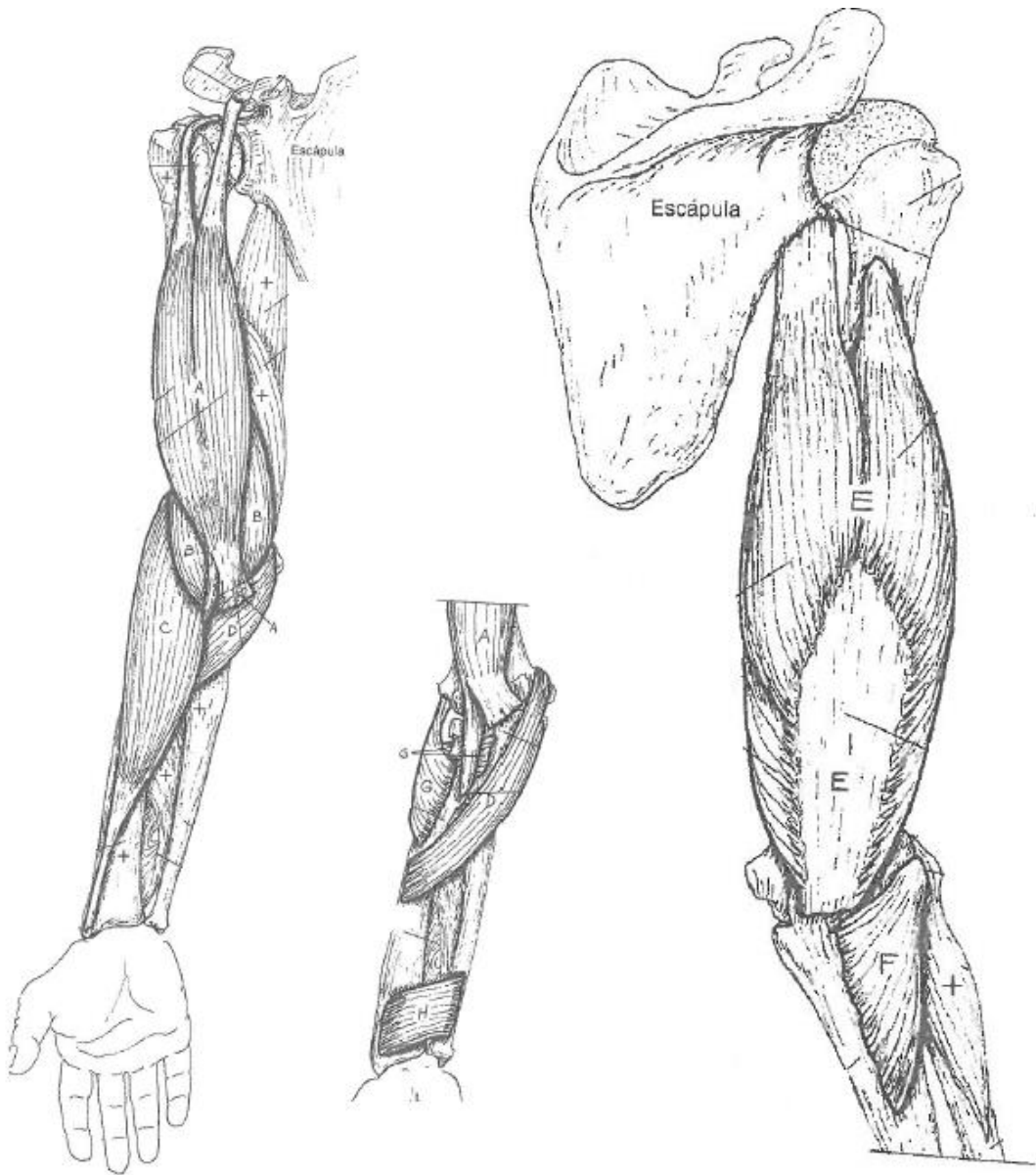

MOVILIZADORES DAS ARTICULACIÓNS DO PULSO E A MAN (páx:58)

